T1のときは、鑑別がつかない
脂肪抑制T1で鑑別がつくようになる



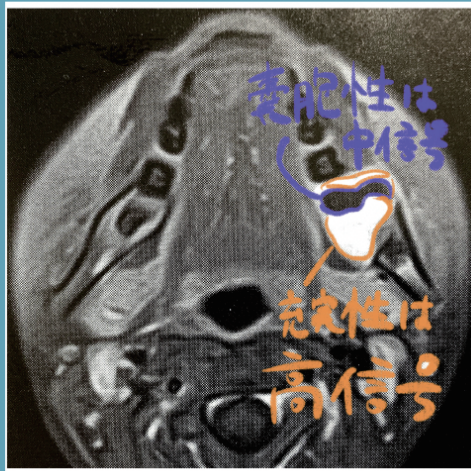

エナメル上皮腫の典型症例(充実・多嚢胞)
(脂肪抑制造影T1)



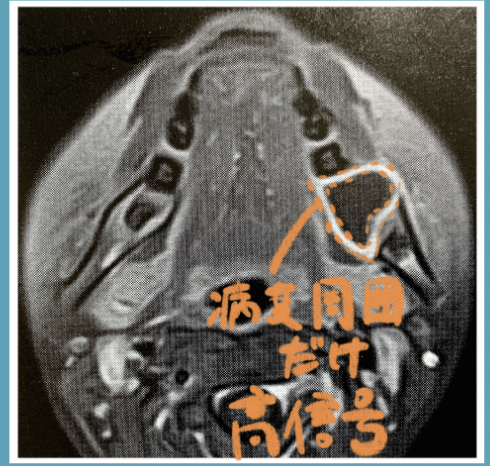

エナメル上皮腫の単嚢胞型
(脂肪抑制造影T1)



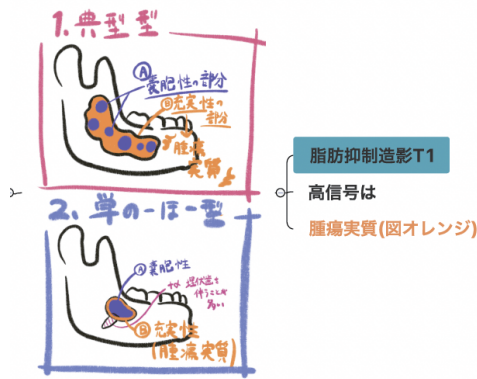

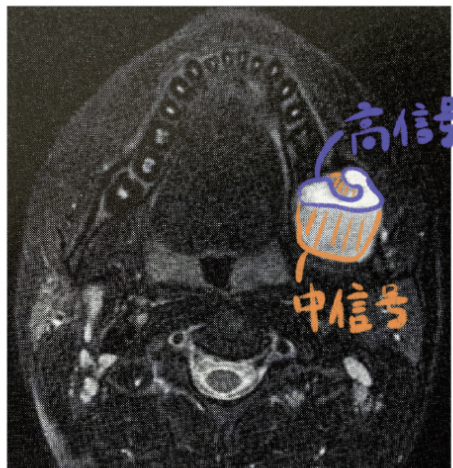

エナメル上皮腫の典型症例(充実・多嚢胞)
(脂肪抑制T2)



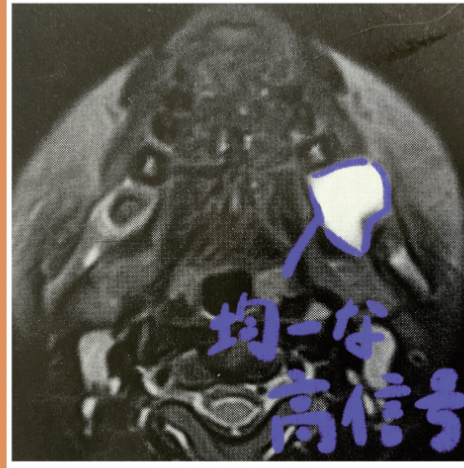

エナメル上皮腫の単嚢胞型
(脂肪抑制T2)



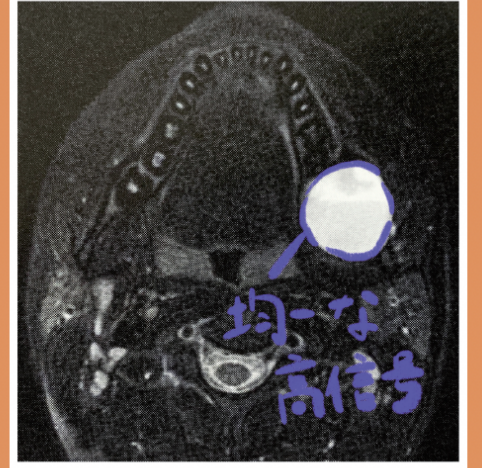

含歯性嚢胞
(脂肪抑制T2)

